



THIS BOOKLET IS SHOWCASING PATIENTS
BEFORE AND AFTER TREATMENT WITH
CRYOSUGERY.

EACH PATIENT TREATED IS A TESTAMENT TO OUR CONTINUED FOCUS ON SERVING PROFESSIONALS AND PATIENTS WITH THE BEST CRYOSUGERY.



TREATMENT OF SKIN LESION IN A HORSE



CASE

Specie: Horse Age: 11 years
Breed: Araber Name: Joana

Gender: Mare

Indication: Sarcoid, placed at left udder. Sarcoid is the most common form of skin cancer in horses.

Treatment (under anestasia):

Freeze/thaw times for 1. treatment: 5×15 seconds Freeze/thaw times for 2. treatment: 6×15 seconds Freeze/thaw times for 3. treatment: 5×15 seconds Freeze/thaw times for 4. treatment: 5×15 seconds

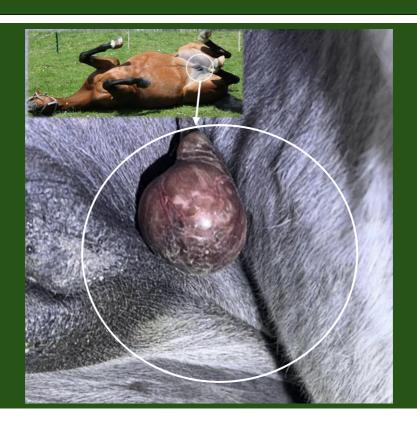

The horse Joana - SARCOID

- 1. Treatment: 5 x 15 seconds
- 2. Treatment: 6 x 15 seconds

1. TREATMENT: 5 x 15 seconds

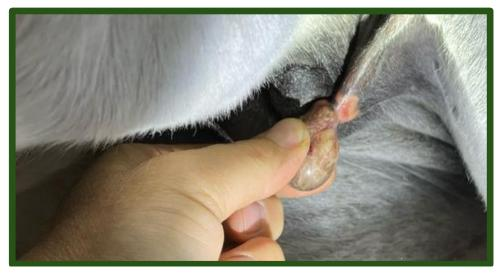

2. TREATMENT AFTER 7 DAYS: 6 x 15 seconds

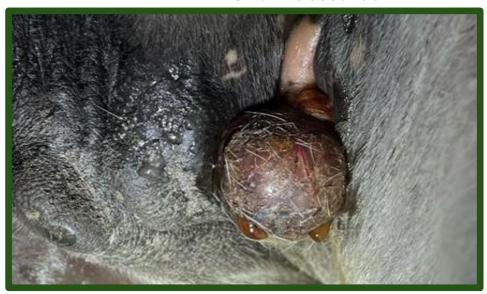

The horse Joana - SARCOID

- 3. Treatment: 5 x 15 seconds.
- 4. Treatment: 5 x 15 seconds.

THE SARCOID FELL OFF 14 DAYS AFTER THE 1. TREATMENT

3. TREATMENT AFTER 7 DAYS: 5 x 15 seconds About to fall off.



4. TREATMENT AFTER 7 DAYS: 5 x 15 seconds Result: The sarcoid fell off.

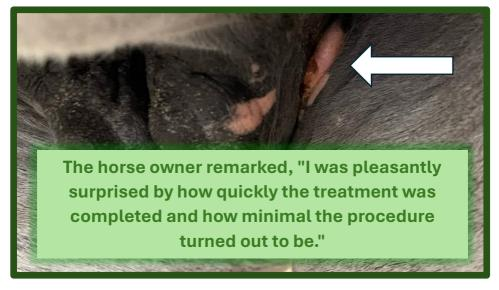



TREATMENT OF SKIN LESIONS IN DOGS







The dog Mollie – WART

- Sprayed once 5 x 15 seconds
- No side effects were observed.
- Wart fell of 3 days after treatment

Before

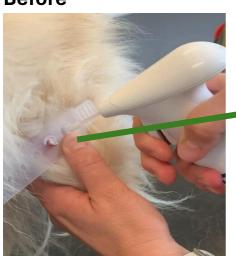

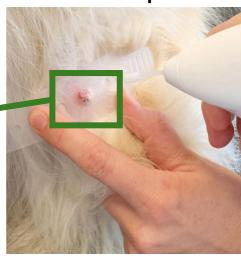

After

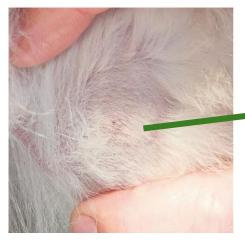

After - close-up

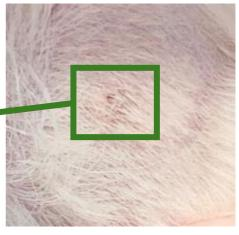

The dog Alba - WART

- Sprayed 5 x 5 seconds
- No side effects were observed
- Wart fell of 3 days after treatment

Before

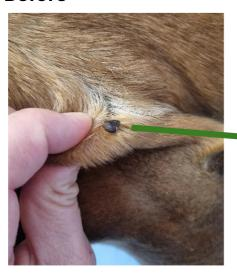

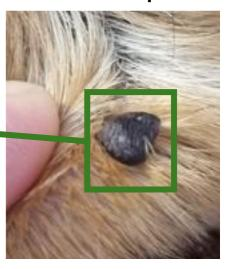

After

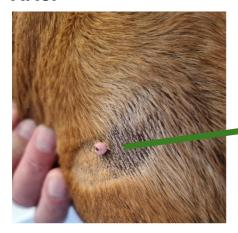

After - close-up

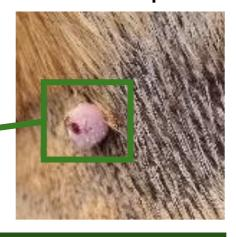

The dog Eddie - WART

- Sprayed once 5 x 15 seconds
- No side effects were observed
- Wart fell of 2-3 days after treatment

Before

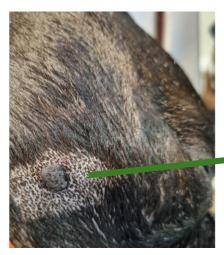

Before close-up



After

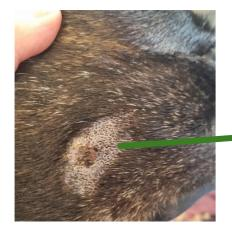

After - close-up

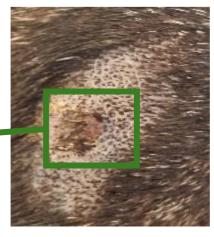

The dog Wito - WART

- Sprayed once 5 x 15 seconds
- No side effects were observed
- Wart fell of 2 days after treatment

Before





After



After - close-up

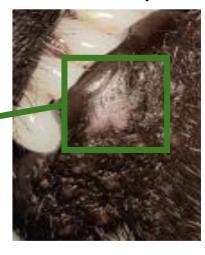

The dog Ellie – PAPILLOMA

- Sprayed once 5 x 15 seconds
- No side effects were observed
- Wart fell of 3 days after treatment

Before

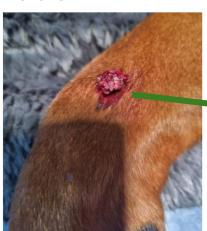

Before close-up

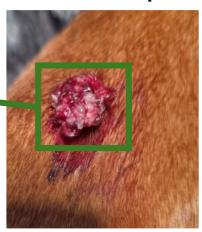

After

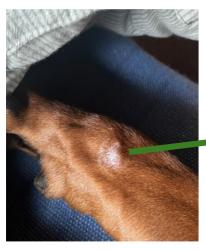

After - close-up

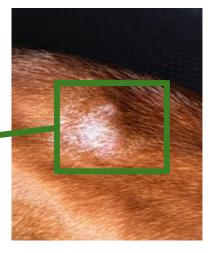

The dog Bella – WART

- Sprayed once 2 x 3 seconds
- No side effects were observed
- Wart fell of 2-3 days after treatment

Before



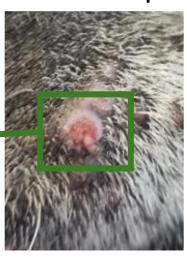

After



After - close-up



The dog Antonia - WART

- Freeze/thaw time 3 x 5 seconds
 - Cryo used as anesthesia
- Surgical removal following anesthesia
 - No side effects observed

Before

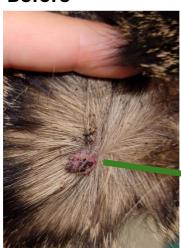

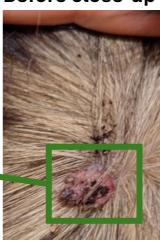

After

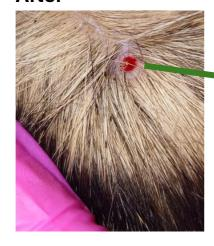

After - close-up

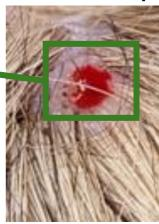

The dog Benno – WART in the perianal region

- Freeze/thaw time 3 x 5 seconds
 - Cryo used as anesthesia
- Surgical removal following anesthesia
 - No side effects observed

Before

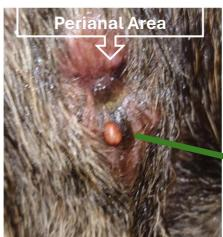

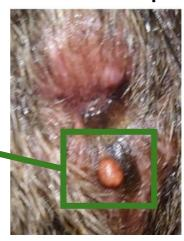

After

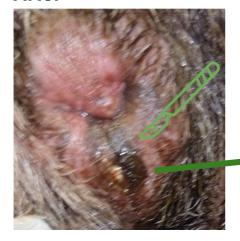

After - close-up

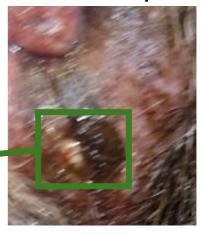

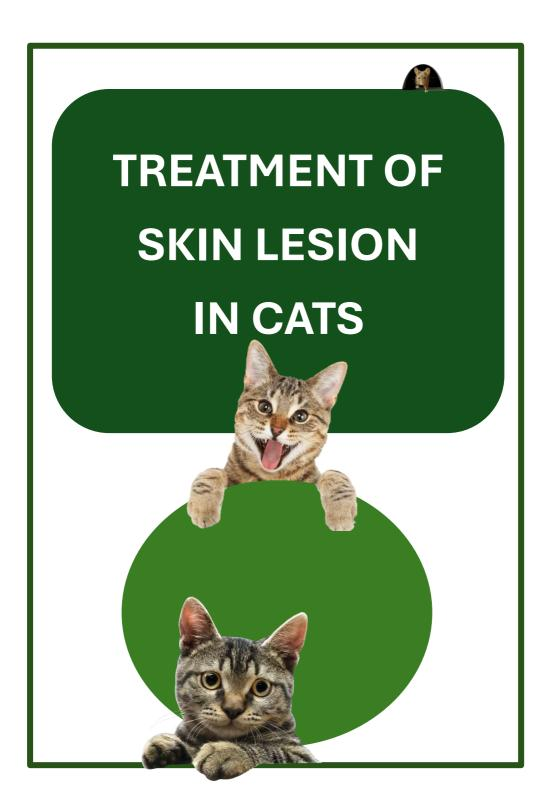

The cat Ludvig - SQUAMOUS CELL CARCINOMA

- Sprayed once 1 x 45 second
- No side effects were observed
- Successful treatment outcome observed after 1 month

Before

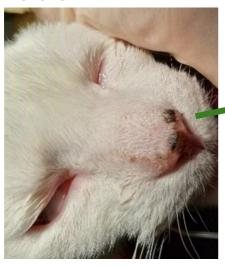

Before close-up

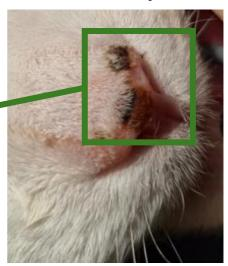

After



After - close-up

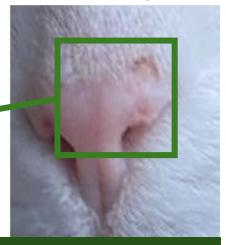

The veterinarian confirmed Ludvig shows no signs of cancer



BIBAWO Medical A/S is a Danish family-owned medical device company that is ISO 13.485 certified.

We have developed & introduced cryosurgery in several European countries, the USA and India. We have a continued focus on developing and introducing the best available cryosurgical equipment to the benefit of professionals and patients worldwide – in doing so we honor our values of being "Decent, Long-Term Focused and Business Oriented".

